

15-years-old male with painful shoulder -Image

Subbarao Kakarla*

What is the diagnosis?



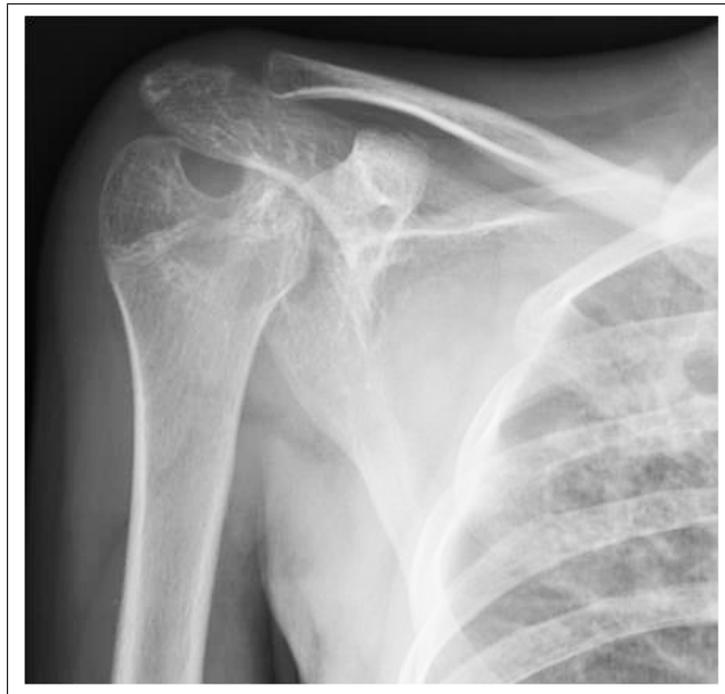

***Corresponding author:** Prof. Kakarla Subbarao, MS, D.Sc. (HON), FRCP, FACR, FICP, FSASMA, FCCP, FICR, FCGP, Chairman, KIMS Foundation and Research Centre, Minister Road, Secunderabad - 500003, Telangana, India. Email: subbaraokakarla25@gmail.com

Citation: Kakarla S. Medical quiz: 15-years-old male with painful shoulder -Image. J Med Sci Res. 2019; 7(2):61.

Answer for the Medical Quiz:

15-years-old male with painful shoulder -Image

Tuberculosis sicca, Note the infiltration in lung.